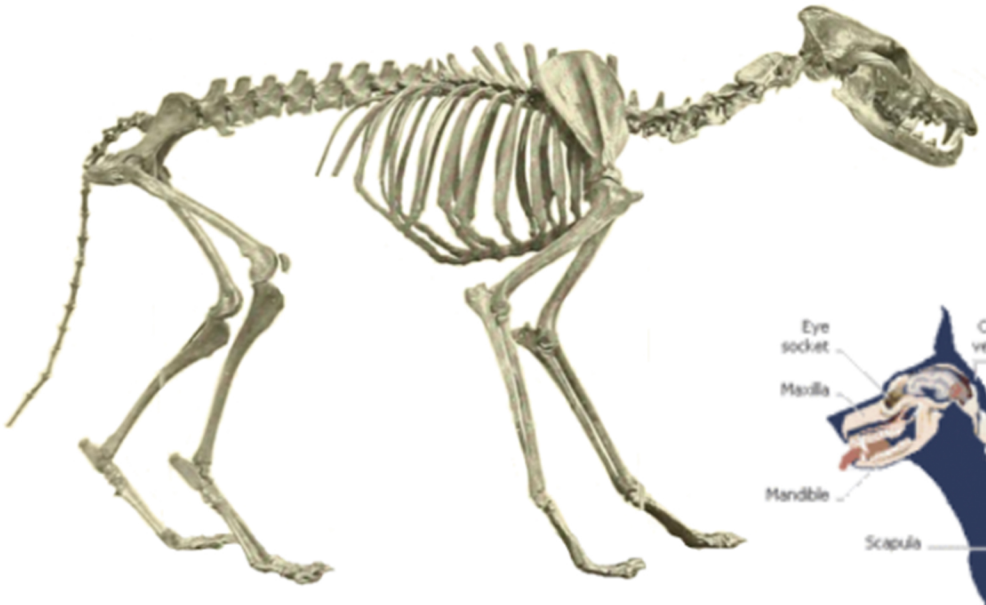

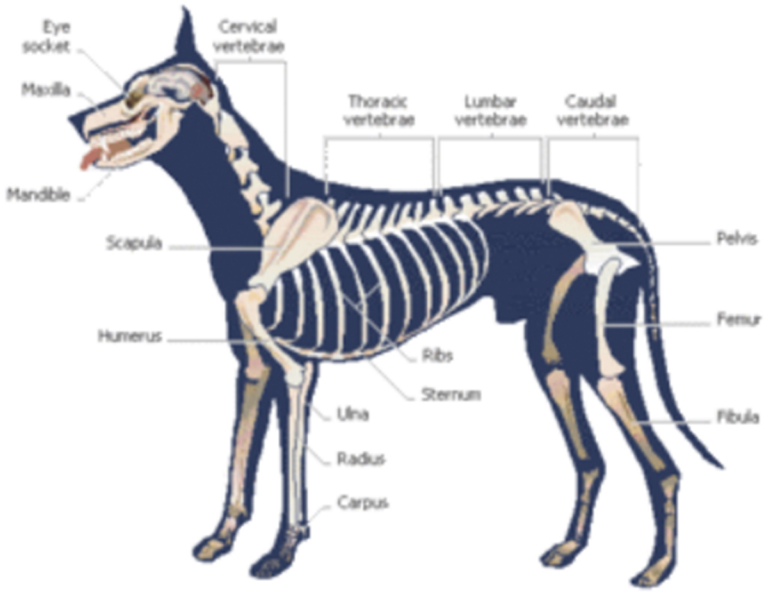
Eye socket
Maxilla
Mandible
Cervical vertebrae
Thoracic vertebrae
Lumbar vertebrae
Caudal vertebrae
Scapula
Humerus
Ribs
Sternum
Ulna
Radius
Carpus
Pelvis
Femur
Fibula

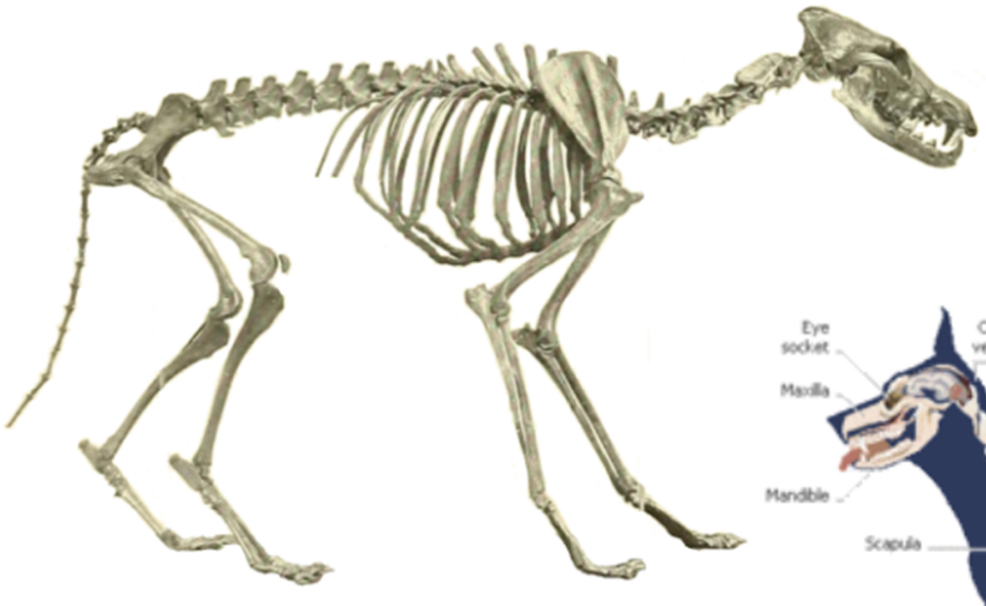

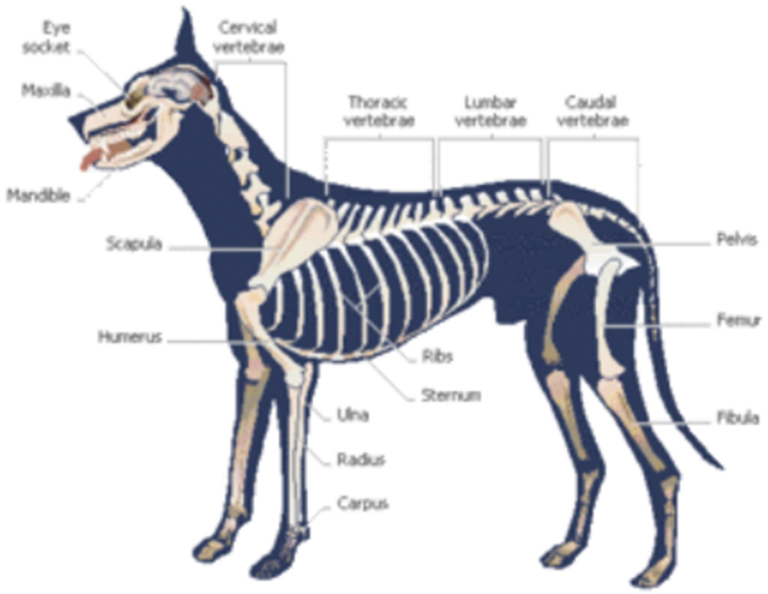
Eye socket
Maxilla
Mandible
Cervical vertebrae
Thoracic vertebrae
Lumbar vertebrae
Caudal vertebrae
Scapula
Humerus
Ribs
Sternum
Ulna
Radius
Carpus
Pelvis
Femur
Fibula