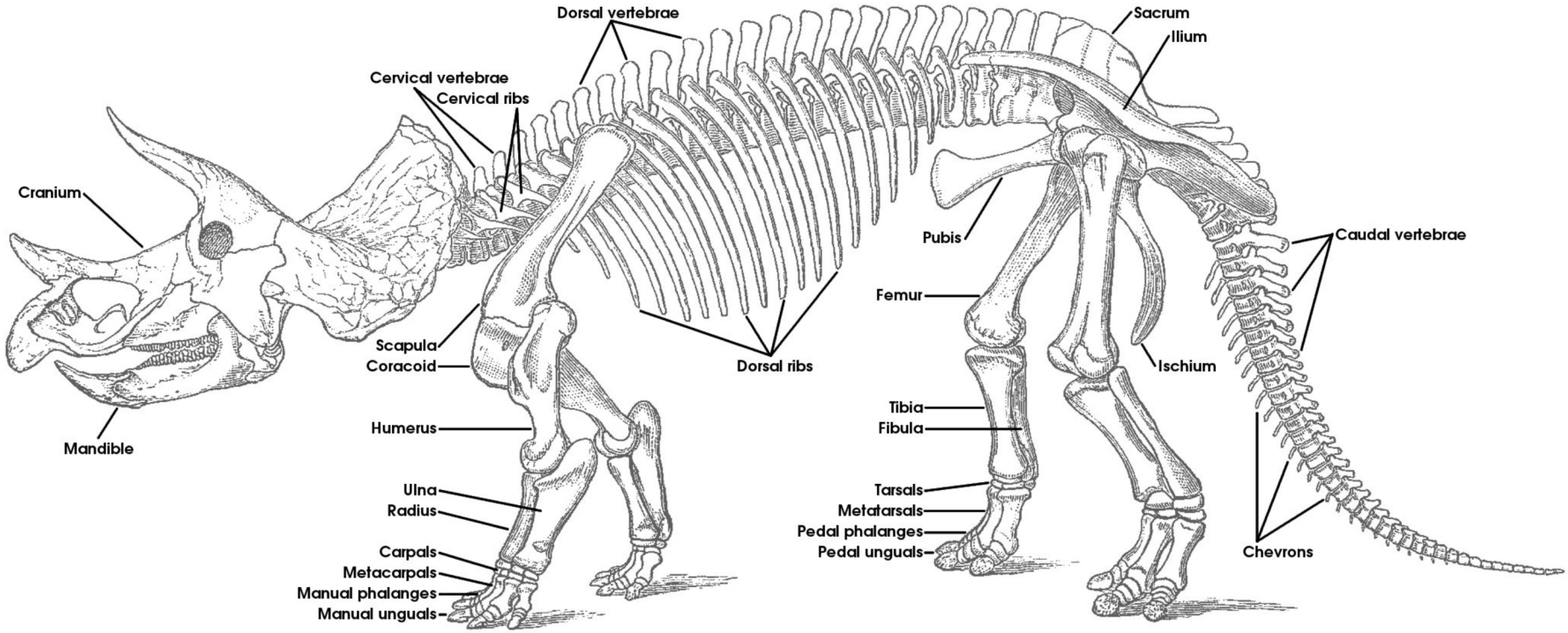



Dorsal vertebrae
Sacrum
Ilium
Cervical vertebrae
Cervical ribs
Cranium
Pubis
Caudal vertebrae
Femur
Scapula
Coracoid
Dorsal ribs
Ischium
Tibia
Fibula
Humerus
Mandible
Ulna
Radius
Tarsals
Metatarsals
Pedal phalanges
Pedal unguals
Carpals
Metacarpals
Manual phalanges
Manual unguals
Chevrons