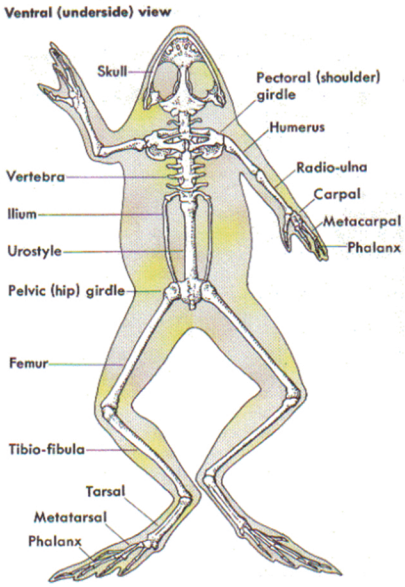
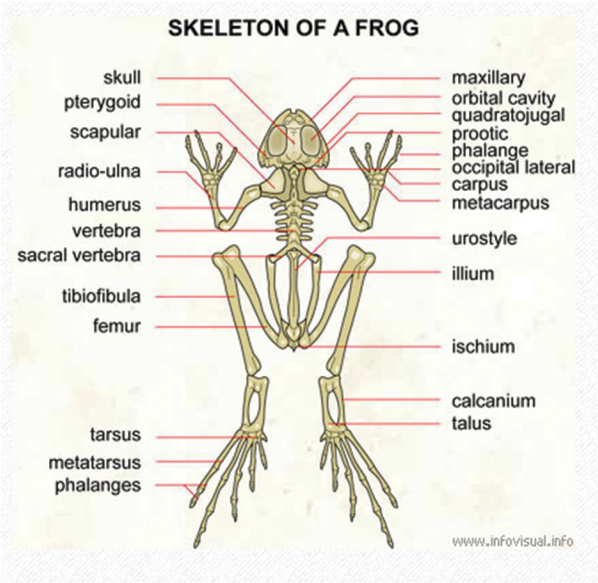
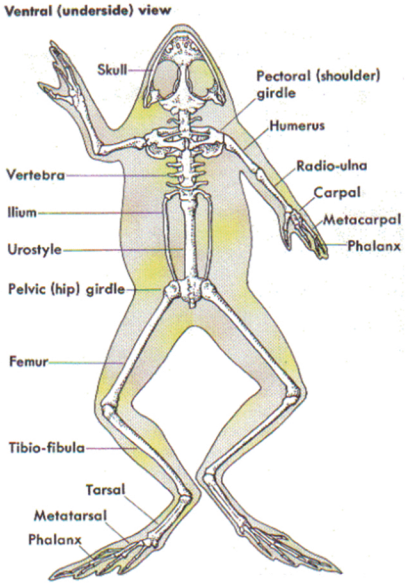
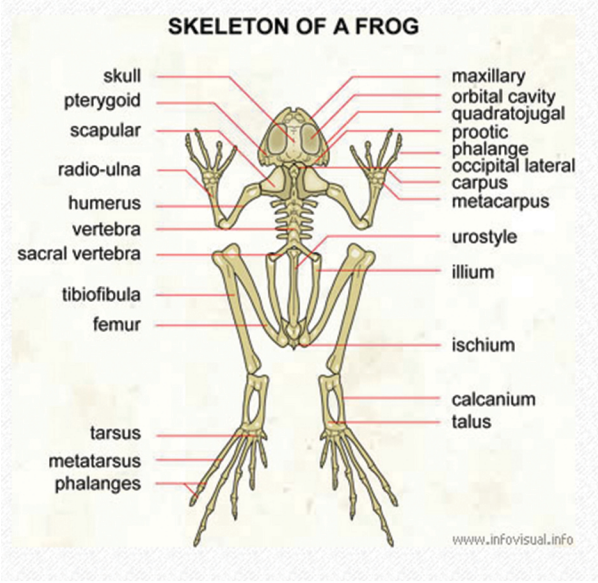



Ventral (underside) view
Skull
Pectoral (shoulder) girdle
Humerus
Radio-ulna
Carpal
Metacarpal
Phalanx
Vertebra
Ilium
Urostyle
Pelvic (hip) girdle
Femur
Tibio-fibula
Tarsal
Metatarsal
Phalanx


SKELETON OF A FROG
skull
pterygoid
scapular
radio-ulna
humerus
vertebra
sacral vertebra
tibiofibula
femur
maxillary
orbital cavity
quadratojugal
prootic
phalange
occipital lateral
carpus
metacarpus
urostyle
illium
ischium
calcanium
talus
tarsus
metatarsus
phalanges
www.infovisual.info




Ventral (underside) view
Skull
Pectoral (shoulder) girdle
Humerus
Radio-ulna
Carpal
Metacarpal
Phalanx
Vertebra
Ilium
Urostyle
Pelvic (hip) girdle
Femur
Tibio-fibula
Tarsal
Metatarsal
Phalanx


SKELETON OF A FROG
skull
pterygoid
scapular
radio-ulna
humerus
vertebra
sacral vertebra
tibiofibula
femur
maxillary
orbital cavity
quadratojugal
prootic
phalange
occipital lateral
carpus
metacarpus
urostyle
illium
ischium
calcanium
talus
tarsus
metatarsus
phalanges
www.infovisual.info